2/6
FIG. 2



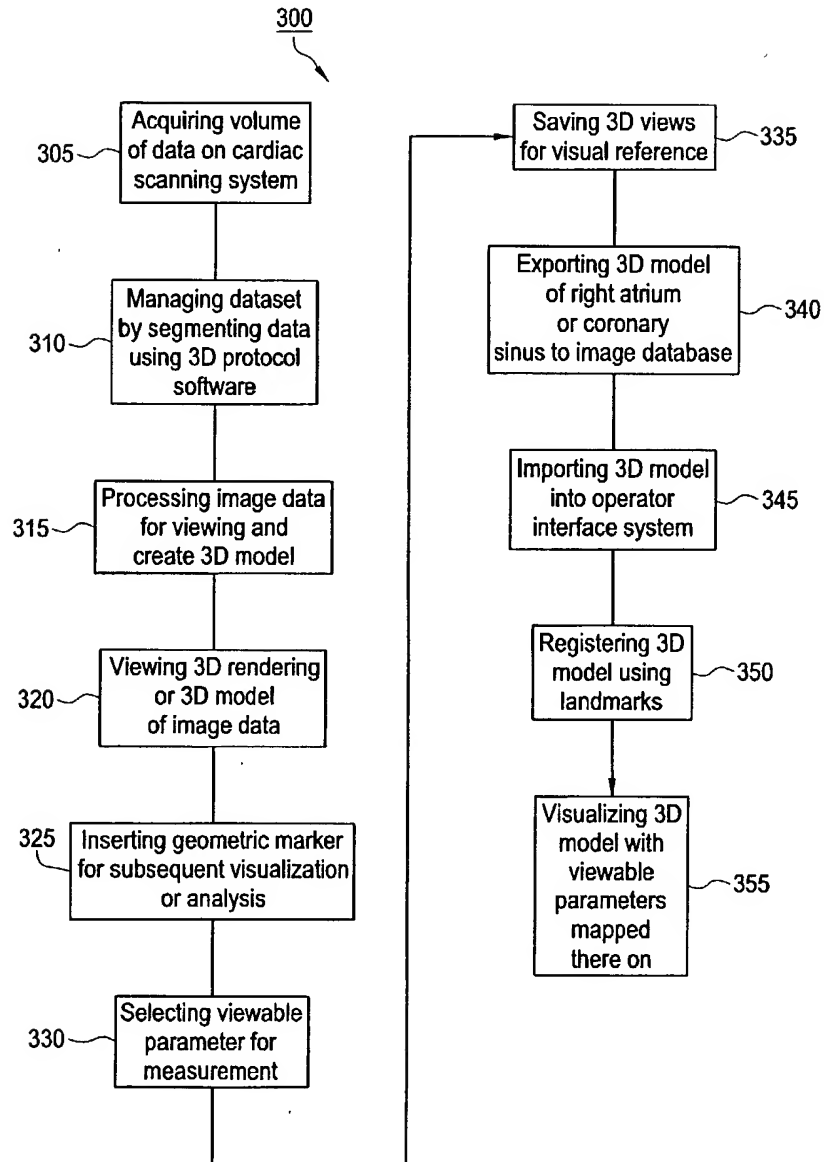

3/6



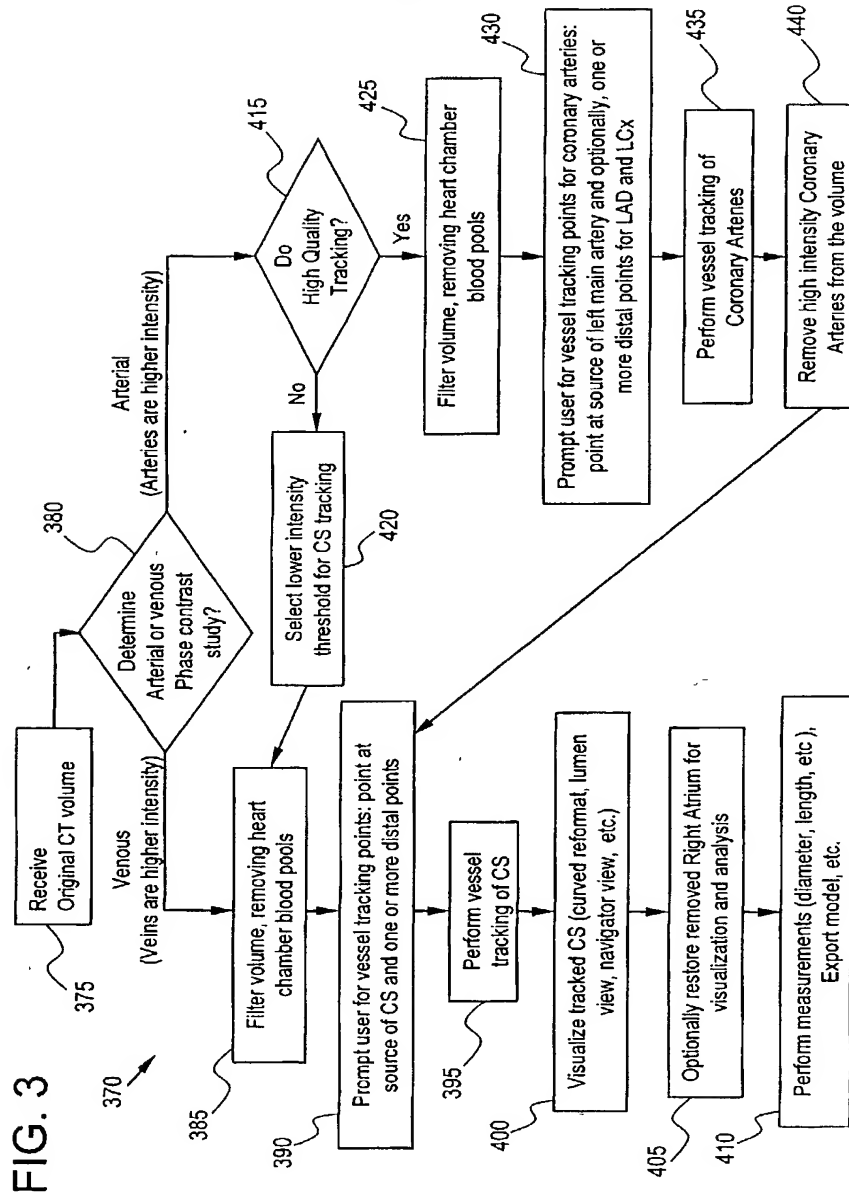

4/6

FIG. 4

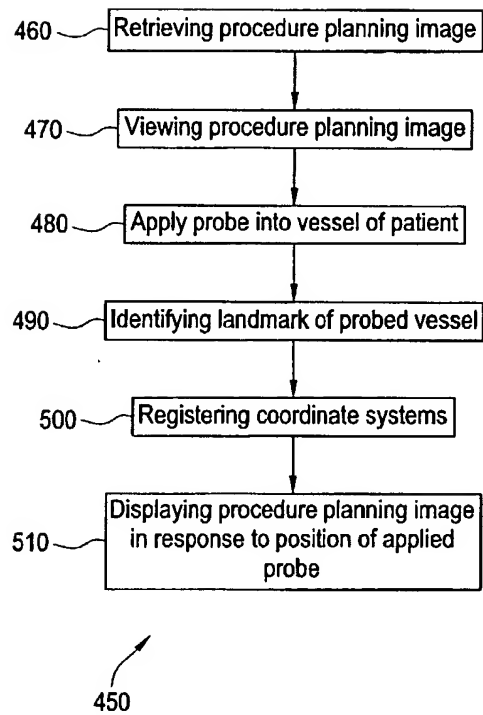

FIG. 5

Navigator View of CS Origin from within the Right Atrium

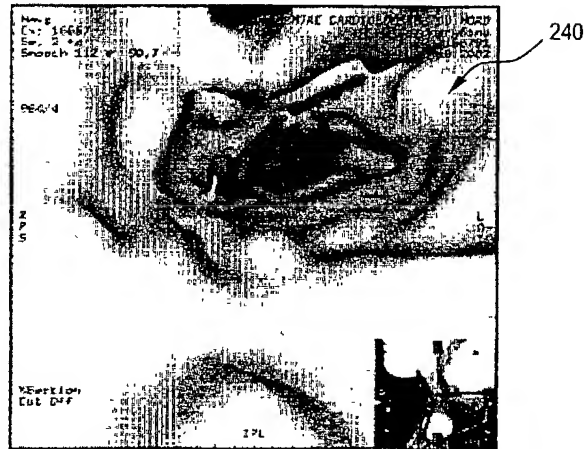

FIG. 6

Navigator view within CS near intersection of CS and circumflex

